ACR Appropriateness Criteria[®] on Nonpalpable Mammographic Findings (Excluding Calcifications)

Mary S. Newell, MD^a, Robyn L. Birdwell, MD^b, Carl J. D'Orsi, MD^c, Lawrence W. Bassett, MD^d, Mary C. Mahoney, MD^e, Lisa Bailey, MD^{f,g}, Wendie A. Berg, MD, PhD^h, Jennifer A. Harvey, MDⁱ, Cheryl R. Herman, MD^j, Stuart S. Kaplan, MD^k, Laura Liberman, MD^I, Ellen B. Mendelson, MD^m, Jay R. Parikh, MDⁿ, Rachel Rabinovitch, MD^o, Eric L. Rosen, MD^p, M. Linda Sutherland, MD^q

Screening mammography can detect breast cancer before it becomes clinically apparent. However, the screening process identifies many false-positive findings for each cancer eventually confirmed. Additional tools are available to help differentiate spurious findings from real ones and to help determine when tissue sampling is required, when short-term follow-up will suffice, or whether the finding can be dismissed as benign. These tools include additional diagnostic mammographic views, breast ultrasound, breast MRI, and, when histologic evaluation is required, percutaneous biopsy. The imaging evaluation of a finding detected at screening mammography proceeds most efficiently, cost-effectively, and with minimization of radiation dose when approached in an evidence-based manner. The appropriateness of the above-referenced tools is presented here as they apply to a variety of findings often encountered on screening mammography; an algorithmic approach to workup of these potential scenarios is also included. The recommendations put forth represent a compilation of evidence-based data and expert opinion of the ACR Appropriateness Criteria[®] Expert Panel on Breast Imaging.

Key Words: Appropriateness Criteria[®], breast imaging, mammography, breast ultrasound, breast MRI, percutaneous breast biopsy

J Am Coll Radiol 2010;7:920-930. Copyright © 2010 American College of Radiology

SUMMARY OF LITERATURE REVIEW

With improved imaging techniques, screening mammography enables the early detection of smaller cancers. Most lesions detected mammographically are benign. Noncalcified lesions of concern on screening mammography include masses, bilateral masses, focal asymmetries, and architectural distortion. Benchmark data based on information from the Breast Cancer Surveillance Consortium report a positive predictive value in 33% of biopsies performed [1]. The mean cancer detection rate reported for screening mammography is 4.7/1,000

^aEmory University, Atlanta, Georgia.

^bBrigham and Women's Hospital, Harvard Medical School, Boston, Massachusetts.

^cEmory University Hospital, Atlanta, Georgia.

^dUniversity of California, Los Angeles, School of Medicine, Los Angeles, California.

^eUniversity of Cincinnati, Cincinnati, Ohio.

^fAlta Bates Summit Medical Center, Oakland, California.

^gAmerican College of Surgeons, Chicago, Illinois.

^hJohns Hopkins at Green Spring, Lutherville, Maryland.

ⁱUniversity of Virginia Medical Center, Charlottesville, Virginia.

^jMallinckrodt Institute of Radiology, St Louis, Missouri.

^kMount Sinai Medical Center, Miami Beach, Florida.

¹Memorial Sloan-Kettering Cancer Center, New York, New York.

^mNorthwestern University, Chicago, Illinois.

ⁿSwedish Medical Center, Seattle, Washington.

[°]University of Colorado Cancer Center, Denver, Colorado.

PSeattle Cancer Care Alliance, Seattle, Washington.

^qNewport Diagnostic Center, Newport Beach, California.

Corresponding author and reprints: Mary S. Newell, MD, American College of Radiology, 1891 Preston White Drive, Reston, VA 20191; e-mail: mary.newell@emoryhealthcare.org.

The ACR seeks and encourages collaboration with other organizations on the development of the ACR Appropriateness Criteria[®] through society representation on expert panels. Participation by representatives from collaborating societies on the expert panel does not necessarily imply society endorsement of the final document.

trauma; next examination to perform			
			Relative
Radiologic Procedure	Rating	Comments	Radiation Level
Mammography diagnostic	9		•
Mammography short-interval follow-up	1		•••
Ultrasound breast	1		0
MRI breast without and with contrast	1		0
Core biopsy breast	1		Not specified
Note: Rating scale: 1, 2, and 3 = usually not appropriate; 4, 5, and 6 = may be appropriate; 7, 8, and 9 = usually appropriate. See Appendix A for additional steps in the workup of these patients.			

Variant 1. Architectural distortion seen on screening mammography; no history of prior surgery or

mammograms, with a mean invasive cancer size of 13 mm [2,3].

Normal soft-tissue densities can simulate a mass, and additional mammographic or ultrasound evaluation may be necessary to determine the presence of a true mass. Masses are 3-D structures with convex outward contours. Asymmetric breast tissue is planar, often with concave outward contours and if new or enlarging on screening mammography should be further evaluated with diagnostic imaging. Similarly, when a new or enlarging mass is suspected, additional imaging is necessary, using additional views and possibly ultrasound [4-6]. When a mass is detected mammographically, assessment of its shape, margin, density, and size should be performed as outlined in the ACR Breast Imaging Reporting and Data System[®] (BI-RADS[®]) atlas [7-12] (see Variants 1-8).

Ultrasound has the ability to determine the cystic or solid nature of a breast mass and may be helpful in directing biopsy of architectural distortion and suspicious focal asymmetries. Adhering to strict criteria, this technique can separate cystic from solid masses with an accuracy approaching 100% [9]. Using good-quality, highfrequency equipment, cysts as small as 2 to 3 mm in diameter can be demonstrated. However, cysts that are <8 mm or deeper than 3 cm from the skin can be difficult to characterize as anechoic [13,14]. After final mammographic evaluation, round or oval masses with circumscribed, partially obscured, indistinct, or microlobulated margins can be further investigated with ultrasound to characterize simple cysts, complicated cysts, complex cystic and solid masses (a complex mass implies both cystic and solid components), and solid

distortion; no prior examinations available; next examination to perform				
Radiologic Procedure	Rating	Comments	Relative Radiation Level	
Mammography diagnostic	6	Use of a scar marker on the original screening study may preclude the need	* *	

Radiologic Procedure	Rating	Comments	Radiation Level
Mammography diagnostic	6	Use of a scar marker on the original screening study may preclude the need for diagnostic evaluation.	**
Return to screening mammography	4	If the area can be confidently determined to be related to prior surgery (ie, by scar marker) or the sequelae of trauma (eg, presence of fat necrosis), consider return to screening mammography.	**
Mammography short-interval follow-up	1		*
Ultrasound breast	1		0
MRI breast without and with contrast	1		0
Core biopsy breast	1		Not specified
Note: Rating scale: 1, 2, and $3 = usual$	Ilv not appror	priate: 4 5 and 6 = may be appropriate: 7 8 and 9 = μ	sually appropriate. See

Note: Rating scale: 1, 2, and 3 = usually not appropriate; 4, 5, and 6 = may be appropriate; 7, 8, and 9 usually appropriate. See Appendix A for additional steps in the workup of these patients.

up, indistinct, microiobulated or spiculated	margins, next exe		
Radiologic Procedure	Rating	Comments	Relative Radiation Level
Mammography diagnostic	9		**
Mammography short-interval follow-up	1		•••
Ultrasound breast	1		0
MRI breast without and with contrast	1		0
Core biopsy breast	1		Not specified
Note: Rating scale: 1, 2, and 3 = usually not appropriate; 4, 5, and 6 = may be appropriate; 7, 8, and 9 = usually appropriate. See Appendix B for additional steps in the workup of these patients.			

Variant 3. Mass seen on screening mammography (assuming mass has not previously been worked up); indistinct, microlobulated or spiculated margins; next examination to perform

masses [15]. Masses with mammographic findings that are suspicious or highly suggestive of malignancy, or masses with suspicious or typically benign calcifications, do not require ultrasound for assessment, although it can be used to guide needle biopsy if the mass is seen sonographically [15].

The use of MRI to evaluate nonpalpable mammographically occult, suspicious noncalcified lesions is being addressed. Although efficacy as to the reduction of numbers of deaths from breast cancer has not been demonstrated, some of the current uses of MRI include the evaluation of the extent of recently diagnosed breast cancer within the ipsilateral breast [16-18], the assessment of the contralateral breast for clinically and mammographically occult synchronous breast cancer, and the detection of primary occult breast cancer in cases presenting as axillary adenopathy [19,20]. A multi-institutional trial reported in 2007 discovered clinically and mammographically occult breast cancer in 3% of the 969 women who had recent diagnoses of breast cancer in the opposite breast [21]. In part because of the relatively low specificity of breast MRI, screening for breast cancer has only

recently been recommended by the American Cancer Society (ACS) [22] and, on the basis of peer-reviewed literature [23,24] or expert consensus, only for those women with known or suspected gene mutations increasing their susceptibility to develop breast cancer, for those women with at least a 20% to 25% lifetime risk assessment, and for those women who have been treated with chest or mediastinal radiation for Hodgkin's lymphoma \geq 8 years earlier and before the age of 30 years. At this time, the ACS finds no compelling data to support or refute the performance of breast MRI for those women having only personal histories of breast cancer, histories of biopsy-proven lobular neoplasia or atypical ductal hyperplasia, or dense breast tissue. Finally, the ACS recommends against the performance of screening MRI for those women with a <15% lifetime risk.

After appropriate workup of a mammographically detected noncalcified suspicious lesion, which will usually include diagnostic mammography and ultrasound, a final assessment should be assigned according to the BI-RADS guidelines [7]. Articles have validated the approach of following probably benign lesions (category 3),

Variant 4. Mass seen on screening mammography (assuming mass has not previously been worked up); circumscribed margins with no associated suspicious features; new or enlarging compared with prior examinations or no prior examinations available; next examination to perform

Radiologic Procedure	Rating	Comments	Relative Radiation Level
Ultrasound breast	9		0
Mammography diagnostic	5	In selected cases, spot/magnification views may help elucidate margins, exclude intramammary node as etiology.	**
Mammography short-interval follow-up	1		•••
MRI breast without and with contrast	1		0
Core biopsy breast	1		Not specified

Note: Rating scale: 1, 2, and 3 = usually not appropriate; 4, 5, and 6 = may be appropriate; 7, 8, and 9 = usually appropriate. See Appendix B for additional steps in the workup of these patients.

mass, baseline examination of no phores	anninations av	מומטופ, חפאנ פאמרוווזמנוטרדנט ף	enonn.
Radiologic Procedure	Rating	Comments	Relative Radiation Level
Return to screening mammography	8		•••
Mammography short-interval follow-up	3	In selected cases, may	•••
Ultrasound breast	1	be appropriate.	0
MRI breast without and with contrast	1		0
Core biopsy breast	1		Not specified
Note: Rating scale: 1, 2, and $3 =$ usually not appropriate; 4, 5, and $6 =$ may be appropriate; 7, 8, and $9 =$ usually appropriate. See Appendix C for additional steps in the workup of these patients.			

Variant 5. Multiple bilateral masses seen on screening mammography; no suspicious features in any mass; baseline examination or no prior examinations available; next examination to perform.

as outlined in the BI-RADS atlas, to decrease the number of biopsies of benign lesions and potentially substantially reduce cost [25-27]. If a noncalcified lesion is placed in category 4 or 5, a biopsy is warranted. This biopsy is most often performed as a sampling or incisional procedure using stereotactic or ultrasound guidance to obtain a core of tissue or cellular aspirate via the fine-needle technique. However, a core biopsy or needle aspirate should be done with the goal of either shortening the diagnostic process or providing a more cost-effective method of lesion diagnosis compared with excisional biopsy [28,29]. For example, if a solid mass is diagnosed as fibroadenoma on core biopsy and then undergoes surgical excision for any of a variety of reasons, cost has been added and the diagnostic procedure lengthened with no gain. On the other hand, a core biopsy may be used to provide histology for a category 5 lesion so that excision and sentinel node biopsy can be done simultaneously, avoiding separate trips to the operating room.

There are advantages and disadvantages to core needle biopsy and fine-needle aspiration biopsy (FNAB) techniques [30,31]. The FNAB technique requires a trained cytopathologist. The report of a multicenter, randomized trial [32-34] demonstrated a 10% insufficiency rate for ultrasound-guided FNAB and up to a 39% insufficiency rate for stereotactically guided FNAB. The overall accuracy for ultrasound-guided FNAB was 77%, whereas for stereotactically guided FNAB, accuracy was only 58%. Percutaneous core biopsy provides tissue samples allowing accurate distinction between in situ and invasive carcinoma. Stereotactic core biopsies may be performed with the patient sitting or on specialized prone tables, and the most commonly sampled lesion type is calcifications. Issues of potential sampling error must be addressed with careful evaluation of imaging-histologic concordance. Technical success is reported in as many as 98% of cases [35], and an average of ≥ 10 samples using 11-gauge vacuum-assisted needles improves accuracy and decreases (but does not eliminate) possible upgrades from atypical ductal hyperplasia to cancer or ductal carcinoma in situ to invasive carcinoma [36-38]. Ultrasound-guided core biopsy, typically used to sample masses, may be successfully performed using either automated 14-gauge needles or vacuum-assisted devices and should include ≥ 4 nonfragmented samples [39-41]. Similar to any percutaneous biopsy sampling, the final

Radiologic Procedure	Rating	Comments	Relative Radiation Leve
Mammography diagnostic	9		**
Ultrasound breast	5	May proceed directly to ultrasound if mass in question is seen in two projections.	0
Mammography short-interval follow-up	1		**
MRI breast without and with contrast	1		0
Core biopsy breast	1		Not specified

Note: Rating scale: 1, 2, and 3 = usually not appropriate; 4, 5, and 6 = may be appropriate; 7, 8, and 9 = usually appropriate. See Appendix C for additional steps in the workup of these patients.

			Relative
Radiologic Procedure	Rating	Comments	Radiation Level
Mammography diagnostic	8		•
Mammography short-interval follow-up	1		••
Return to screening mammography	1		• •
Ultrasound breast	1		0
MRI breast without and with contrast	1		0
Core biopsy breast	1		Not specified

assessment as to follow-up recommendations must include strict vigilance regarding imaging and pathology correlation.

SUMMARY

Screening mammography potentiates the detection of early, clinically occult cancers, with benchmark data demonstrating the mean size at diagnosis to be 13 mm and cancers detected at a rate of 4.7/1,000 screening examinations. Most lesions found on screening mammography, however, are benign, with positive predictive value of 33% for lesions undergoing biopsy.

Additional workup, including diagnostic mammography or ultrasound, may be required to differentiate suspicious findings, such as masses and asymmetries or focal asymmetries, from normal breast tissue. Application of the ACR BI-RADS criteria, terminology, and assessments helps guide management and optimizes communication of findings and recommendations.

Ultrasound is a useful adjunctive tool in the evaluation of abnormal mammographic findings but requires the use of good-quality, high-frequency equipment and application of strict criteria, outlined in the BI-RADS atlas. Breast ultrasound can help differentiate cysts from solid masses, aid in the characterization of solid masses, and guide percutaneous biopsy.

Breast MRI is a technology whose roles and indications are still evolving. Its effectiveness in outlining extent of disease and detecting occult contralateral cancers in newly diagnosed breast cancer patients has been demonstrated; however, mortality reduction has not been confirmed. The ACS has recommended its use as a screening tool in select populations, on the basis of evidence and expert consensus. The ACS recommends against MRI screening in women with a <15% estimated lifetime risk.

Percutaneous biopsy of suspicious lesions can provide accurate tissue diagnosis at decreased cost, precluding the need for surgery in benign, specific cases and allowing definitive single-stage surgical treatment in cases returned as malignant. Core needle biopsy, using either stereotactic or ultrasound guidance, is preferable to fineneedle aspiration cytology, on the basis of sufficiency and accuracy of sampling.

or enlarging from prior examination; next exa	amination to perf	orm	
Padialagia Procedure	Poting	Comments	Relative Radiation Level
Radiologic Procedure	Rating	Comments	Radiation Level
Mammography diagnostic	9		•
Mammography short-interval follow-up	1		•
Return to screening mammography	1		•••
Ultrasound breast	1		0
MRI breast without and with contrast	1		0
Core biopsy breast	1		Not specified

Variant 8. Focal asymmetry or asymmetry (single-view finding) seen on screening mammography; new

Note: Rating scale: 1, 2, and 3 = usually not appropriate; 4, 5, and 6 = may be appropriate; 7, 8, and 9 = usually appropriate. See Appendix D for additional steps in the workup of these patients.

Table 9. Relative radiation level designations				
Relative Radiation Level	Adult Effective Dose Estimate Range (mSv)	Pediatric Effective Dose Estimate Range (mSv)		
0	0	0		
₩	<0.1	<0.03		
	0.1-1	0.03-0.3		
**	1-10	0.3-3		
	10-30	3-10		
**	30-100	10-30		

Note: Relative radiation level assignments for some of the examinations cannot be made, because the actual patient doses in these procedures vary as a function of a number of factors (eg, region of the body exposed to ionizing radiation, the imaging guidance that is used). The relative radiation levels for these examinations are designated as not specified.

RELATIVE RADIATION LEVEL INFORMATION

Potential adverse health effects associated with radiation exposure are an important factor to consider when selecting the appropriate imaging procedure. Because there is a wide range of radiation exposures associated with different diagnostic procedures, a relative radiation level indication has been included for each imaging examination. The relative radiation levels are based on effective dose, which is a radiation dose quantity that is used to estimate population total radiation risk associated with an imaging procedure. Patients in the pediatric age group are at inherently higher risk from exposure, both because of organ sensitivity and longer life expectancy (relevant to the long latency that appears to accompany radiation exposure). For these reasons, the relative radiation level dose estimate ranges for pediatric examinations are lower compared with those specified for adults (Table 9). Additional information regarding radiation dose assessment for imaging examinations can be found in ACR Appropriateness Criteria[®]: Radiation Dose Assessment Introduction [42].

Disclaimer: The ACR Committee on Appropriateness Criteria[®] and its expert panels have developed criteria for determining appropriate imaging examinations for the diagnosis and treatment of specified medical conditions. These criteria are intended to guide radiologists, radiation oncologists, and referring physicians in making decisions regarding radiologic imaging and treatment. Generally, the complexity and severity of a patient's clinical condition should dictate the selection of appropriate imaging procedures or treatments. Only those examinations generally used for the evaluation of a patient's condition are ranked. Other imaging studies necessary to evaluate other coexistent diseases or other medical consequences of this condition are not considered in this document. The availability of equipment or personnel may influence the selection of appropriate imaging procedures or treatments. Imaging techniques classified as investigational by the US Food and Drug Administration have not been considered in developing these criteria, but the

study of new equipment and applications should be encouraged. The ultimate decision regarding the appropriateness of any specific radiologic examination or treatment must be made by the referring physician and radiologist in light of all the circumstances presented in an individual examination.

REFERENCES

- Liberman L, Abramson AF, Squires FB, Glassman JR, Morris EA, Dershaw DD. The breast imaging reporting and data system: positive predictive value of mammographic features and final assessment categories. AJR Am J Roentgenol 1998;171:35-40.
- Rosenberg RD, Yankaskas BC, Abraham LA, et al. Performance benchmarks for screening mammography. Radiology 2006;241:55-66.
- Sickles EA, Miglioretti DL, Ballard-Barbash R, et al. Performance benchmarks for diagnostic mammography. Radiology 2005;235:775-90.
- 4. Feig SA. Breast masses. Mammographic and sonographic evaluation. Radiol Clin North Am 1992;30:67-92.
- Sickles EA. Practical solutions to common mammographic problems: tailoring the examination. AJR Am J Roentgenol 1988;151:31-9.
- Sickles EA. Breast masses: mammographic evaluation. Radiology 1989; 173:297-303.
- D'Orsi CJ, Bassett LW, Berg WA, et al. Breast Imaging Reporting and Data System[®]: ACR BI-RADS-mammography. 4th ed. Reston, Va: American College of Radiology; 2003.
- D'Orsi CJ, Kopans DB. Mammographic feature analysis. Semin Roentgenol 1993;28:204-30.
- Hilton SV, Leopold GR, Olson LK, Willson SA. Real-time breast sonography: application in 300 consecutive patients. AJR Am J Roentgenol 1986;147:479-86.
- Kopans DB. Standardized mammography reporting. Radiol Clin North Am 1992;30:257-64.
- Leung JW, Sickles EA. Developing asymmetry identified on mammography: correlation with imaging outcome and pathologic findings. AJR Am J Roentgenol 2007;188:667-75.
- Sickles EA. The spectrum of breast asymmetries: imaging features, workup, management. Radiol Clin North Am 2007;45:765-71.
- Berg WA, Blume JD, Cormack JB, Mendelson EB. Operator dependence of physician-performed whole-breast US: lesion detection and characterization. Radiology 2006;241:355-65.
- Berg WA, Blume JD, Cormack JB, Mendelson EB, Madsen EL. Lesion detection and characterization in a breast US phantom: results of the ACRIN 6666 Investigators. Radiology 2006;239:693-702.

- Stavros AT, Thickman D, Rapp CL, Dennis MA, Parker SH, Sisney GA. Solid breast nodules: use of sonography to distinguish between benign and malignant lesions. Radiology 1995;196:123-34.
- Bedrosian I, Mick R, Orel SG, et al. Changes in the surgical management of patients with breast carcinoma based on preoperative magnetic resonance imaging. Cancer 2003;98:468-73.
- Berg WA, Gutierrez L, NessAiver MS, et al. Diagnostic accuracy of mammography, clinical examination, US, and MR imaging in preoperative assessment of breast cancer. Radiology 2004;233:830-49.
- Fischer U, Kopka L, Grabbe E. Breast carcinoma: effect of preoperative contrast-enhanced MR imaging on the therapeutic approach. Radiology 1999;213:881-8.
- Morris EA, Schwartz LH, Dershaw DD, van Zee KJ, Abramson AF, Liberman L. MR imaging of the breast in patients with occult primary breast carcinoma. Radiology 1997;205:437-40.
- Orel SG, Weinstein SP, Schnall MD, et al. Breast MR imaging in patients with axillary node metastases and unknown primary malignancy. Radiology 1999;212:543-9.
- Lehman CD, Gatsonis C, Kuhl CK, et al. MRI evaluation of the contralateral breast in women with recently diagnosed breast cancer. N Engl J Med 2007;356:1295-303.
- American Cancer Society. Cancer prevention & early detection facts & figures 2005. Atlanta, Ga: American Cancer Society; 2005.
- Kriege M, Brekelmans CT, Boetes C, et al. Efficacy of MRI and mammography for breast-cancer screening in women with a familial or genetic predisposition. N Engl J Med 2004;351:427-37.
- Warner E, Plewes DB, Hill KA, et al. Surveillance of BRCA1 and BRCA2 mutation carriers with magnetic resonance imaging, ultrasound, mammography, and clinical breast examination. JAMA 2004;292:1317-25.
- Sickles EA. Periodic mammographic follow-up of probably benign lesions: results in 3,184 consecutive cases. Radiology 1991;179:463-8.
- Varas X, Leborgne JH, Leborgne F, Mezzera J, Jaumandreu S, Leborgne F. Revisiting the mammographic follow-up of BI-RADS category 3 lesions. AJR Am J Roentgenol 2002;179:691-5.
- Vizcaino I, Gadea L, Andreo L, et al. Short-term follow-up results in 795 nonpalpable probably benign lesions detected at screening mammography. Radiology 2001;219:475-83.
- Lindfors KK, Rosenquist CJ. Needle core biopsy guided with mammography: a study of cost-effectiveness. Radiology 1994;190:217-22.

- Parker SH, Burbank F, Jackman RJ, et al. Percutaneous large-core breast biopsy: a multi-institutional study. Radiology 1994;193:359-64.
- Ciatto S, Catarzi S, Morrone D, Del Turco MR. Fine-needle aspiration cytology of nonpalpable breast lesions: US versus stereotaxic guidance. Radiology 1993;188:195-8.
- Sickles EA, Parker SH. Appropriate role of core breast biopsy in the management of probably benign lesions. Radiology 1993;188:315.
- Fajardo LL, Pisano ED, Caudry DJ, et al. Stereotactic and sonographic large-core biopsy of nonpalpable breast lesions: results of the Radiologic Diagnostic Oncology Group V study. Acad Radiol 2004;11:293-308.
- Pisano ED, Fajardo LL, Caudry DJ, et al. Fine-needle aspiration biopsy of nonpalpable breast lesions in a multicenter clinical trial: results from the radiologic diagnostic oncology group V. Radiology 2001;219:785-92.
- 34. Pisano ED, Fajardo LL, Tsimikas J, et al; RDOG5 Investigators. Rate of insufficient samples for fine-needle aspiration for nonpalpable breast lesions in a multicenter clinical trial: the Radiologic Diagnostic Oncology Group 5 Study. Cancer 1998;82:679-88.
- Jackman RJ, Marzoni FA Jr. Stereotactic histologic biopsy with patients prone: technical feasibility in 98% of mammographically detected lesions. AJR Am J Roentgenol 2003;180:785-94.
- Berg WA. Image-guided breast biopsy and management of high-risk lesions. Radiol Clin North Am 2004;42:935-46.
- Jackman RJ, Burbank F, Parker SH, et al. Stereotactic breast biopsy of nonpalpable lesions: determinants of ductal carcinoma in situ underestimation rates. Radiology 2001;218:497-502.
- Lomoschitz FM, Helbich TH, Rudas M, et al. Stereotactic 11-gauge vacuum-assisted breast biopsy: influence of number of specimens on diagnostic accuracy. Radiology 2004;232:897-903.
- Fishman JE, Milikowski C, Ramsinghani R, Velasquez MV, Aviram G. US-guided core-needle biopsy of the breast: how many specimens are necessary? Radiology 2003;226:779-82.
- Philpotts LE, Hooley RJ, Lee CH. Comparison of automated versus vacuum-assisted biopsy methods for sonographically guided core biopsy of the breast. AJR Am J Roentgenol 2003;180:347-51.
- Schueller G, Jaromi S, Ponhold L, et al. US-guided 14-gauge core-needle breast biopsy: results of a validation study in 1352 cases. Radiology 2008; 248:406-13.
- 42. American College of Radiology. ACR Appropriateness Criteria[®]: radiation dose assessment introduction. Available at: http://www. acr.org/SecondaryMainMenuCategories/quality_safety/app_criteria/ RRLInformation.aspx. Accessed September 13, 2010.

APPENDIX A

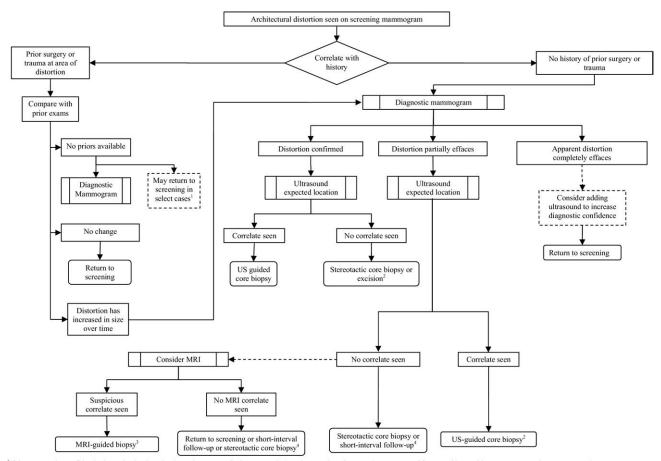

¹If the area can be confidently determined to be related to prior surgery (ie, by scar marker) or the sequelae of trauma (eg, presence of fat necrosis), consider return to screening mammography. ²Excision if distortion not amenable to percutaneous biopsy. If radial scar/complex sclerosing lesion is a likely diagnosis, consider excision rather than percutaneous biopsy. However, preoperative core biopsy may still be appropriate, such that if malignancy is unexpectedly found, a comprehensive surgical approach can be undertaken prospectively. ³Place a marking clip; obtain postprocedure mammogram to confirm concordance with original mammographic finding. ⁴Depends on initial level of suspicion.

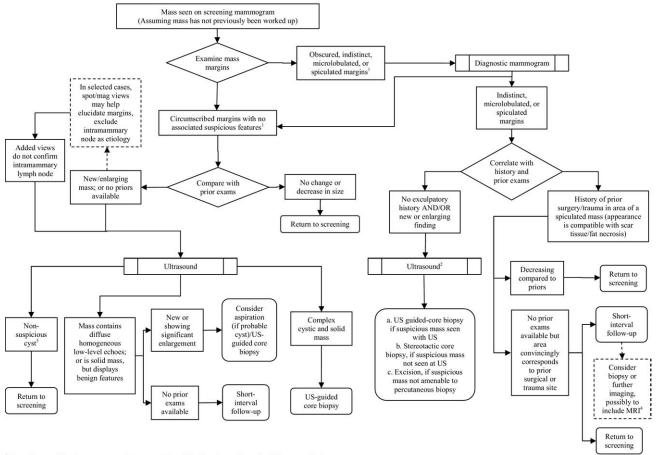

APPENDIX B

¹If suspicious calcifications are present in the mass; biopsy is indicated regardless of stability or margination.

²Ultrasound to exclude unlikely possibility of a nonsuspicious cyst. If cyst is documented, may return to screening or consider short-interval follow-up. ³Includes simple cysts, clustered microcysts, cysts with mobile debris, fluid/debris levels, and thin (<0.5 mm) septa; however, the sonographic identification of a cyst in the region of a spiculated mass should NOT

be considered concordant; stereotactic biopsy should be pursued. ⁴If there is not exact concordance in location or characteristic appearance between mass and site of prior surgery/trauma, consider biopsy or further imaging.

APPENDIX C

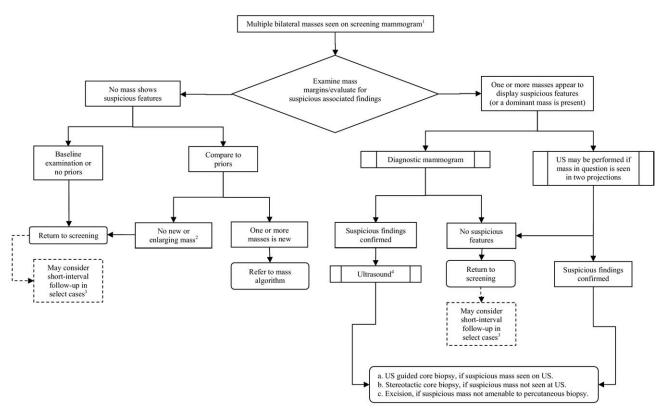

¹This should include at least two masses in one breast and at least one mass in the other breast. ²Enlargement of one or more masses over time, assuming circumscribed margins AND no suspicious features, can be considered normal variation and does not necessitate further evaluation. ³Short-interval follow-up to confirm stability if a more conservative approach is desired. ⁴If cyst is documented, may return to screening or consider short-interval follow-up.

Focal asymmetry or asymmetry (single-view finding) seen on screening mammogram¹ (Stable for at least 1 year) Return to screening No prior exams available Compare with prior examin nation __L Consider adding ultrasound, to ensure absence of subtle suspicious New or enlarging finding - 7 Diagnostic mammogram Asymmetry fully effaces, Diagnostic mammogram compatible with superimposition² Asymmetry confirmed Asymmetry fully effaces, compatible with superimposition2 Noneffacing asymmetry or additional spicious features (architectural distortion. suspicious calcifications, mass) * Consider adding ultrasound, Ultrasound to insure absence of subtle suspicious finding Ultrasound Return to screening No correlate seen Correlate seen No correlate seen5

Global asymmetries — in the absence of a suspicious correlate on physical examination or change over time — represent normal anatomic variants and can be dismissed as BI-RADS 2 benign. Premenopausal status/hormone replacement therapy may account for developing focal/global asymmetries; consider such history when evaluating an asymmetry. ²Area should be carefully examined to exclude subtle suspicious findings (eg, low-density masses, distortions).

US-guided core biopsy4

Area should be carefully examined to exclude studie subjects indings (eg, tow-tensity masses, usion tons). ¹Excision if asymmetry not amenable to percutaneous biopsy. ⁴Leave marking elip to confirm concordance with original mammographic finding. ⁵Meticulous sonographic examination of area is required to exclude subtle areas of shadowing, which may signal the presence of a cancer. Identification of a hyperechoic correlate (ie, normal fibroglandular tissue) of similar size and shape may preclude the need for short-term follow-up or biopsy. ⁶Depends on level of suspicion.

Short-interval follow-up or stereotactic

core biopsy or excision

Stereotactic core biopsy or excision3

APPENDIX D